



Algi-White

Clinical study on Diabetic Foot Ulcer (DFU)

Case 1 (1/4)

- DFU at heal
- Female, 80 years old



7/5



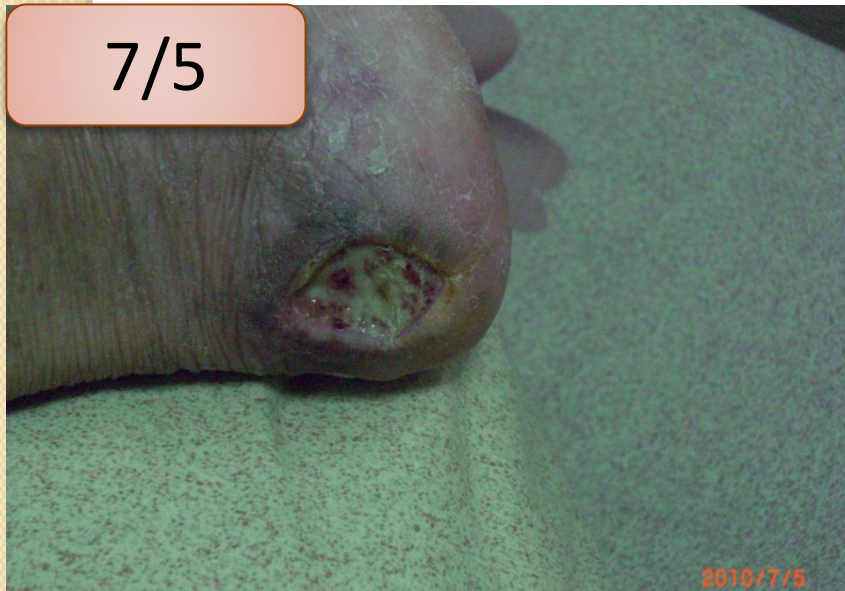

Clear slough from the wound bed

7/21



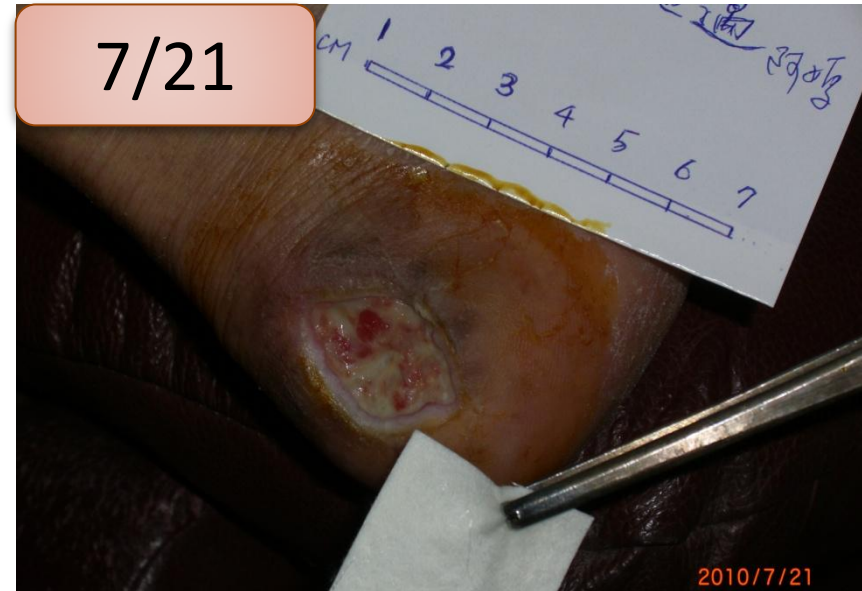

Two weeks later, the slough disappeared w/o anti-bacteria agent

(2/4)



8/13



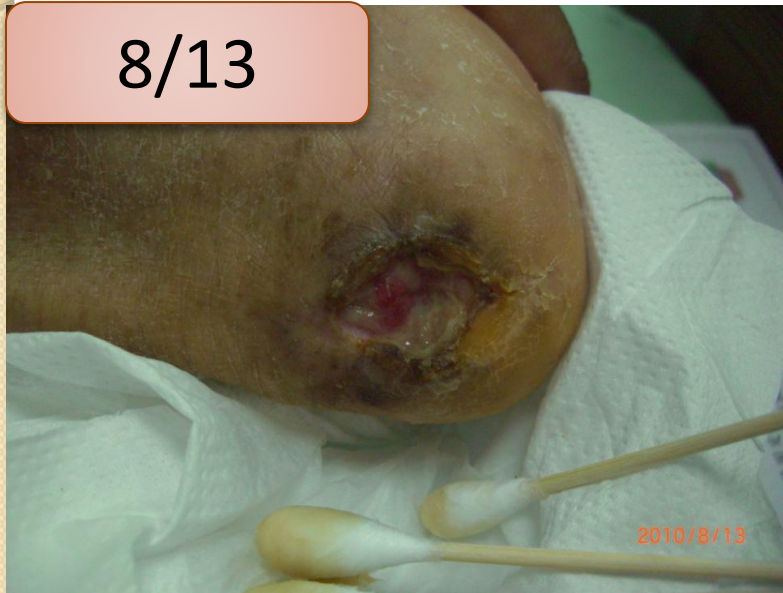

DFU dried up and shrunk.

8/27



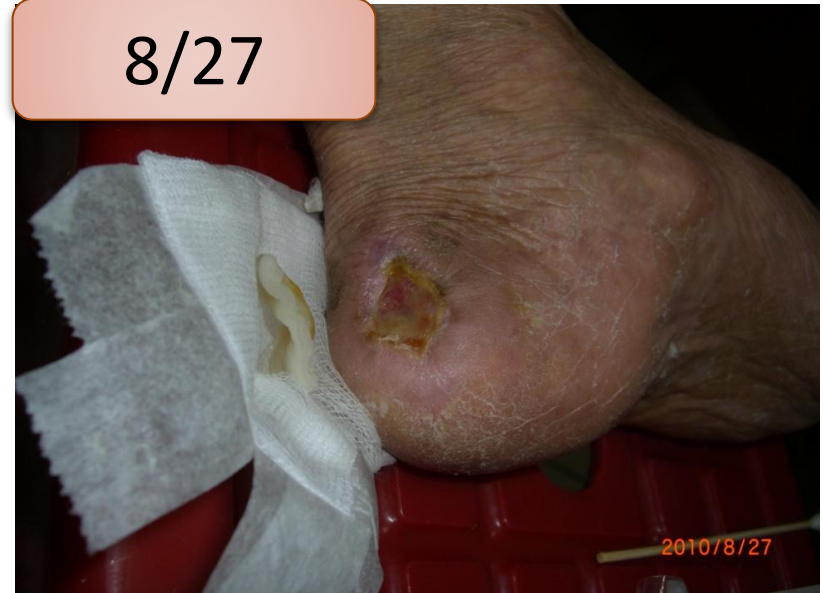

The DFU clearly gets smaller with increasing granulations.

(3/4)



9/9



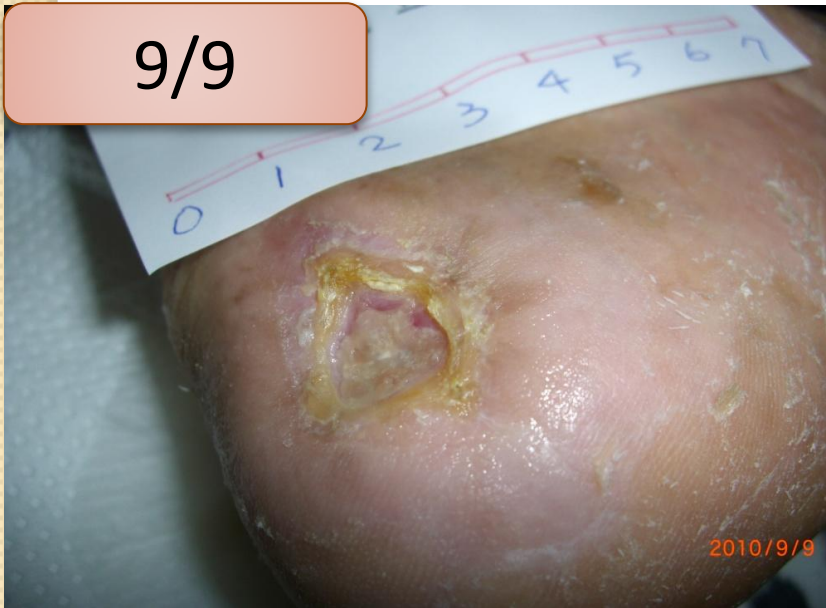

Healing continues.

10/1



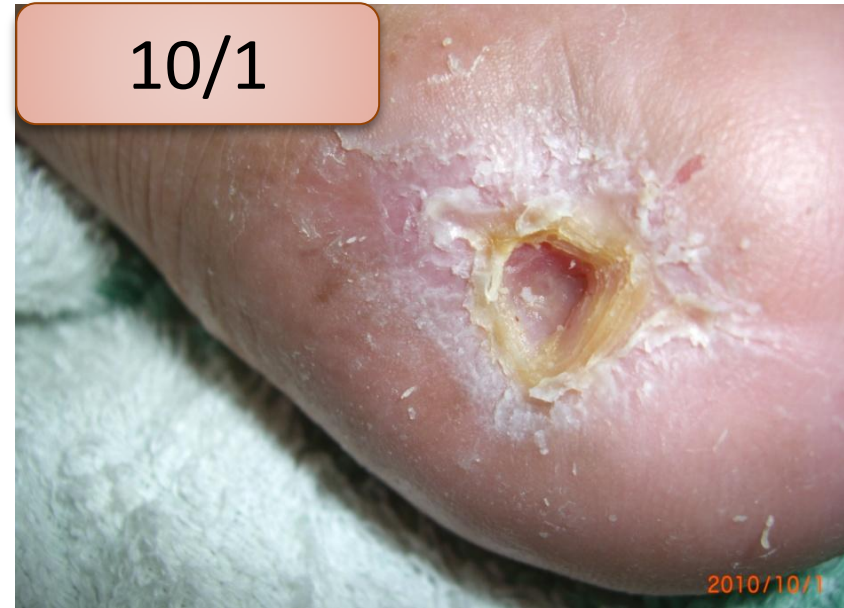

Wound keeps healing after 90-day treatment.

(4/4)



10/13



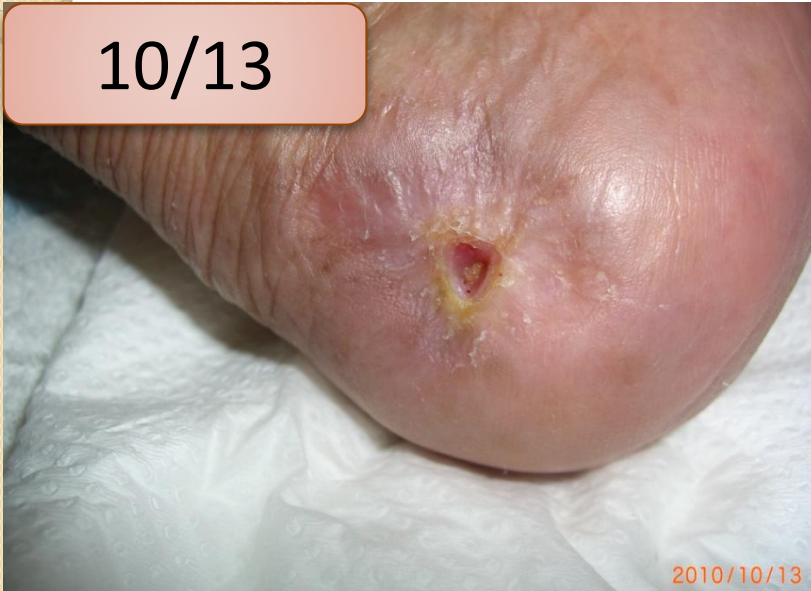

Treating came to an end.
No anti-bacteria or
debridement was
arranged to the patient.

4/24



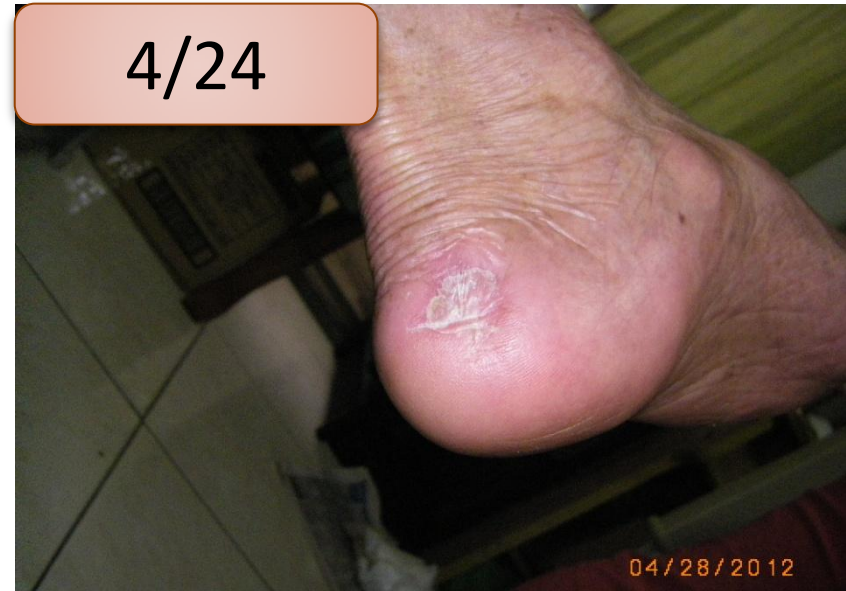

The course took 120 days
and employed 43 pieces
of Algi-white. Total
material cost was USD 83.